

YOUNG WOMAN WITH REPETITIVE FAST PALPITATIONS
MULHER JOVEM COM PALPITAÇÕES RÁPIDAS DE REPETIÇÃO
MUJER JOVEN CON PALPITACIONES RÁPIDAS REPETITIVAS

Perguntas

1. Qual o diagnóstico da taquicardia?
2. O que aconteceu após adenosina?
3. Qual a conduta?

Questions

1. Which the tachycardia diagnosis?
2. What happened after IV adenosine?
3. Which the appropriate conduct?

Raimundo Barbosa Barros MD

Coronary Center Hospital de Messejana Dr. Carlos Alberto Studart Gomes Fortaleza-Ceará-Brazil

Mulher, 22 anos, com história prévia de palpitações rápidas ECG da admissão

Woman, 22 years, with previous history of fast palpitations ECG of the admission

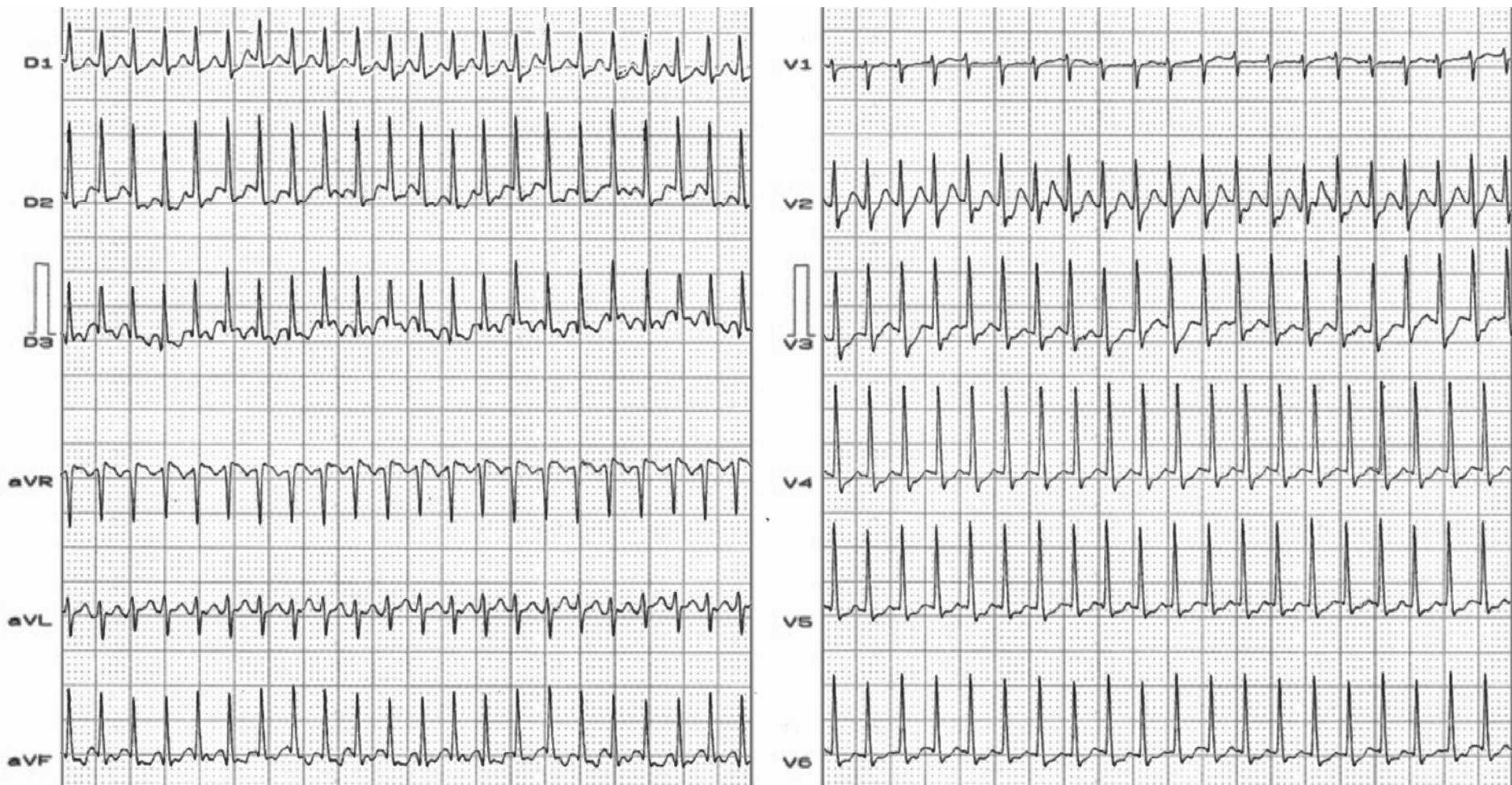

O₂



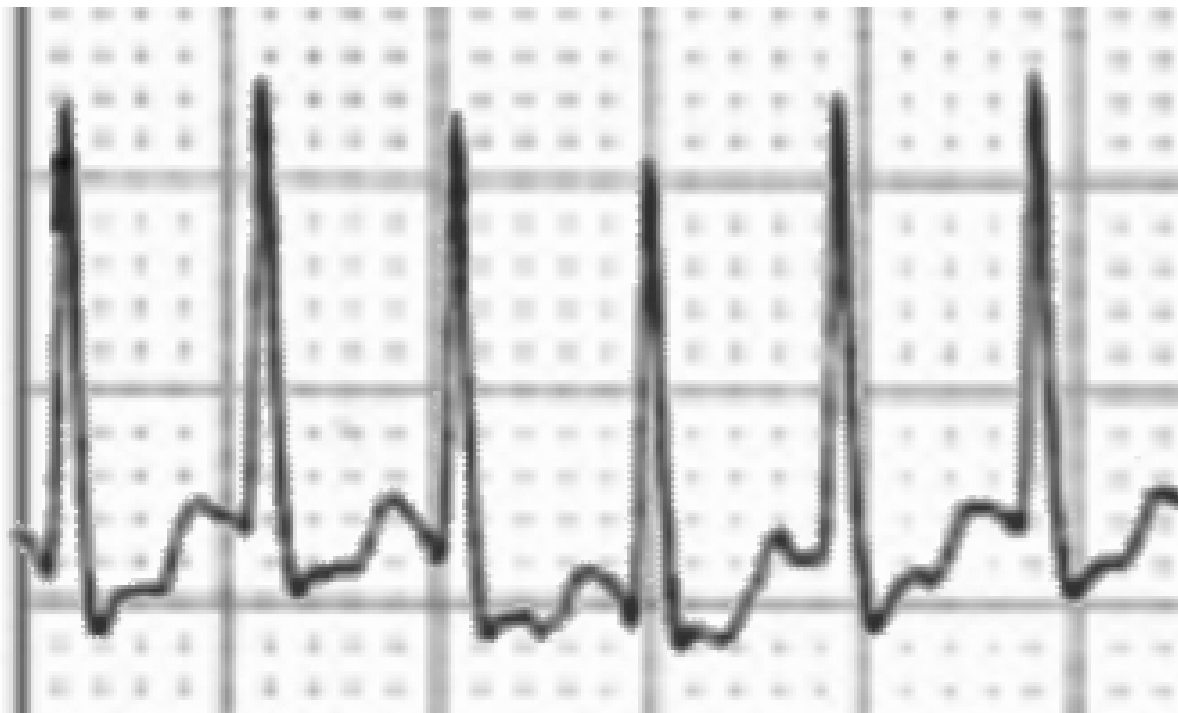

During the event

P





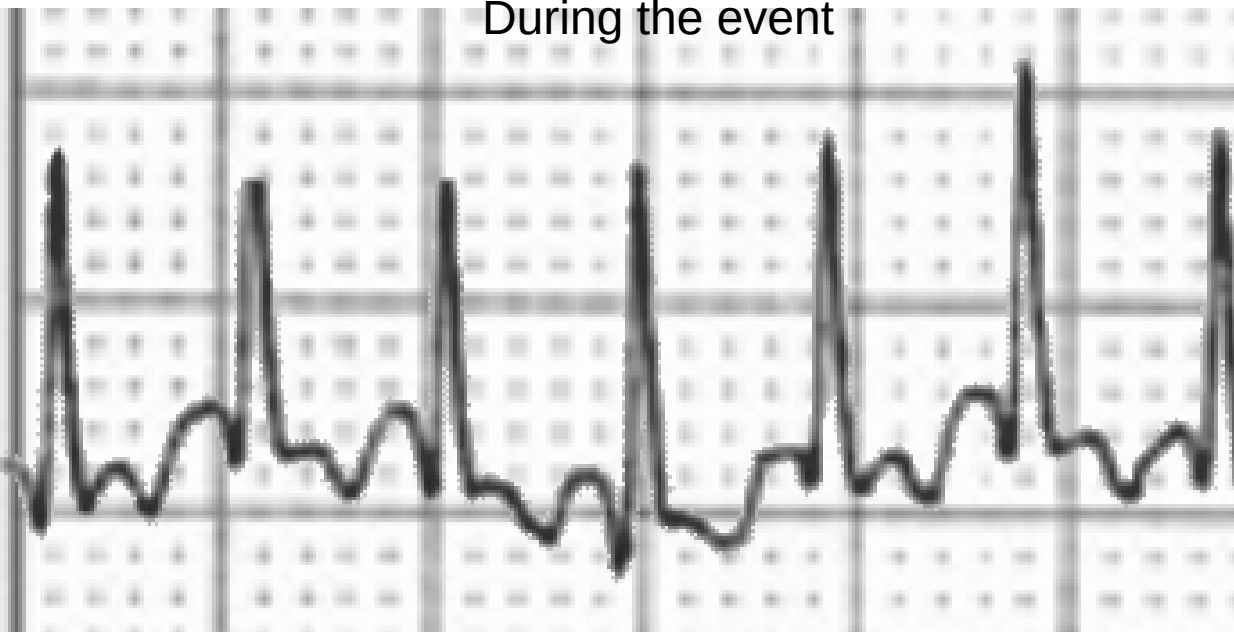

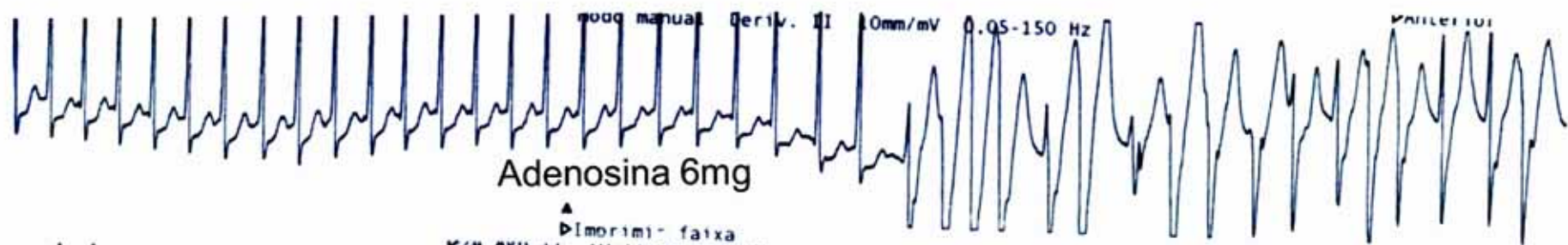

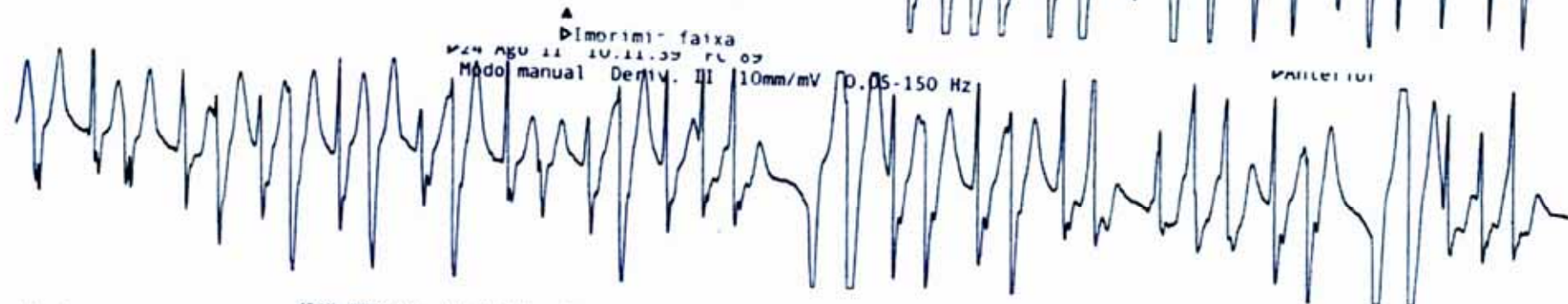

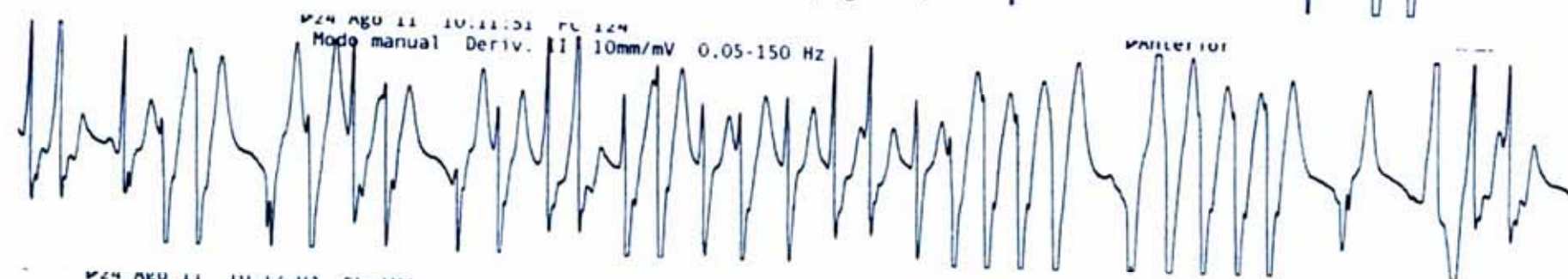

Continuação Continuance



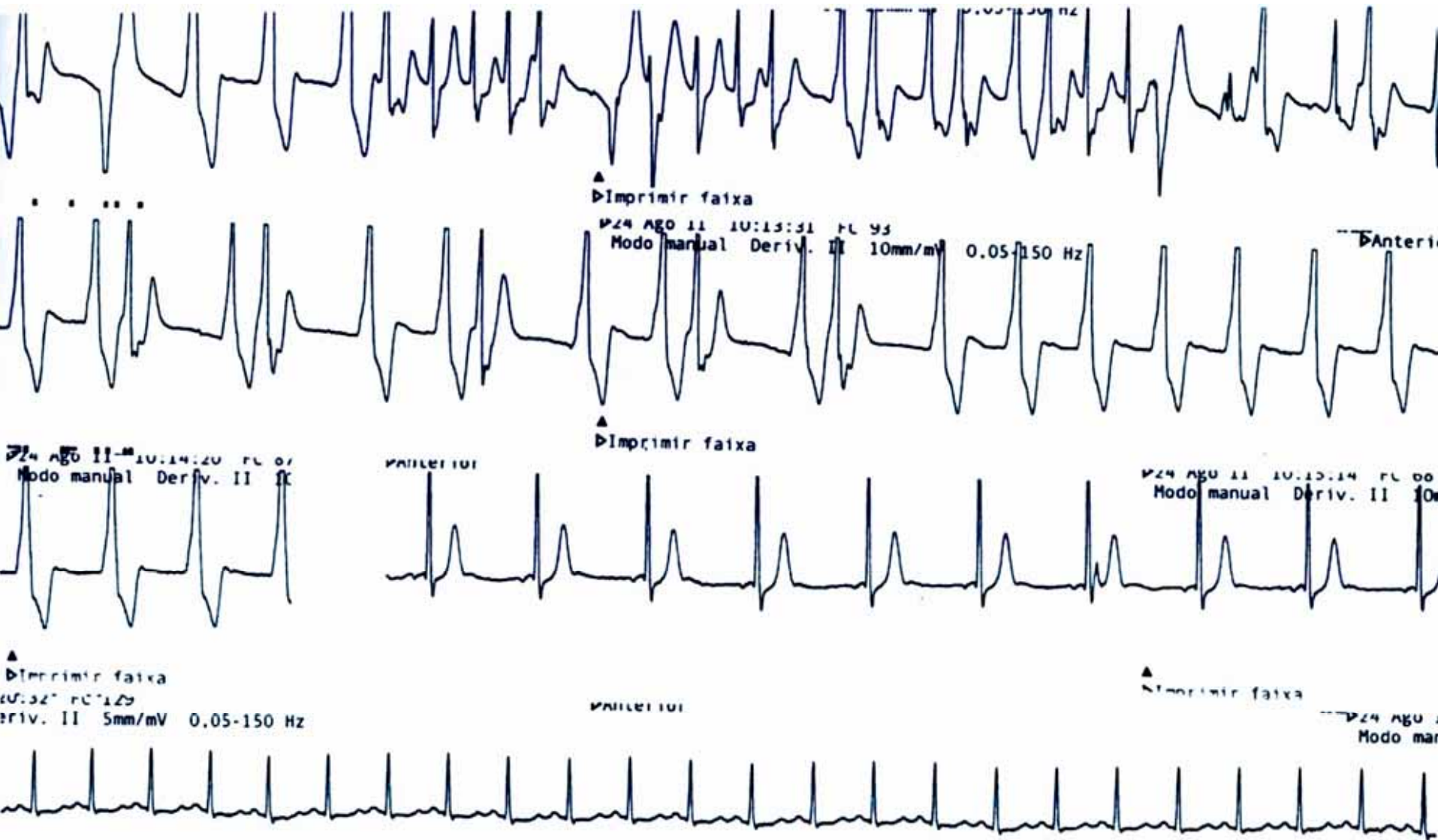

Após 5 minutos
After 5 minutes

