

NAME: LRS
HEIGHT: 1,68m

SEX:FEMALE
BIOTYPE: NORMAL

AGE: 24y.
DATE: 09/09/2003

RACE: BLACK

WEIGHT:54Kg

MEDICATION: DIGOXINA 0,25mg 1X; ENALAPRIL 10 mg 2X; ESPIRONOLACTONA 25mg 1X;
AMIODARONA 200mg 1X; CARVEDILOL; ASS 100mg 2X.



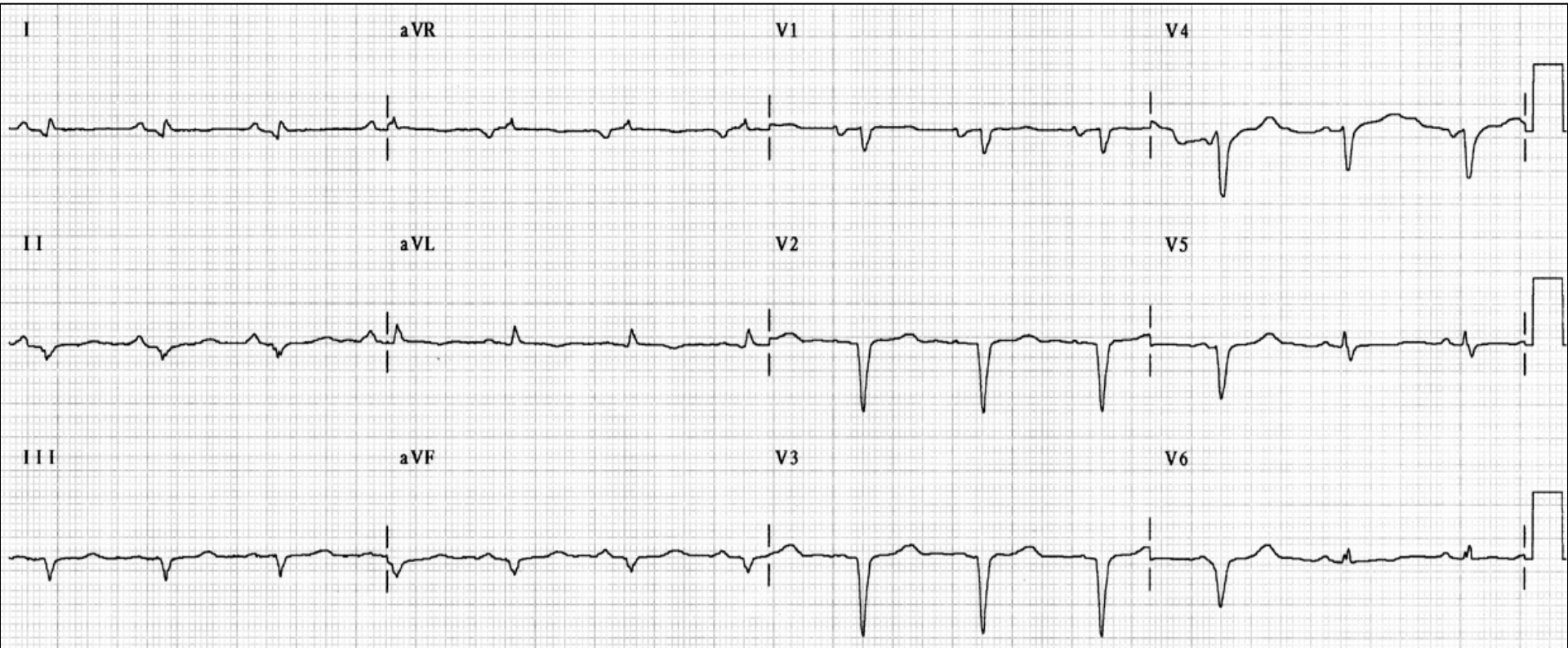

CLINICAL DIAGNOSIS: Chronic Chagasic cardiomyopathy with arrhythmia and heart failure.

ECG DIAGNOSIS: SR; HF: 76bpm; P wave: $\hat{S}AP +40^\circ$. Left atrial enlargement (LAE): final slow negative component in V1 lead; PR interval: 183ms; QRS: $\hat{S}AQRS: -70^\circ$; extreme left atrial deviation: 92ms. QS pattern in DII, DII and aVF: inferior inactive area. QS pattern from V1 to V3: anterior inactive area. QTc: 470ms.

CONCLUSION: LAE + inferior and anterior inactive area.

Sensi.	8
Timer	2 msec
Loop	All Loop
Sagittal	Right
Z Axis	Back
Filter	Hum
	Muscle
	Drift

VECTOCARDIOGRAM



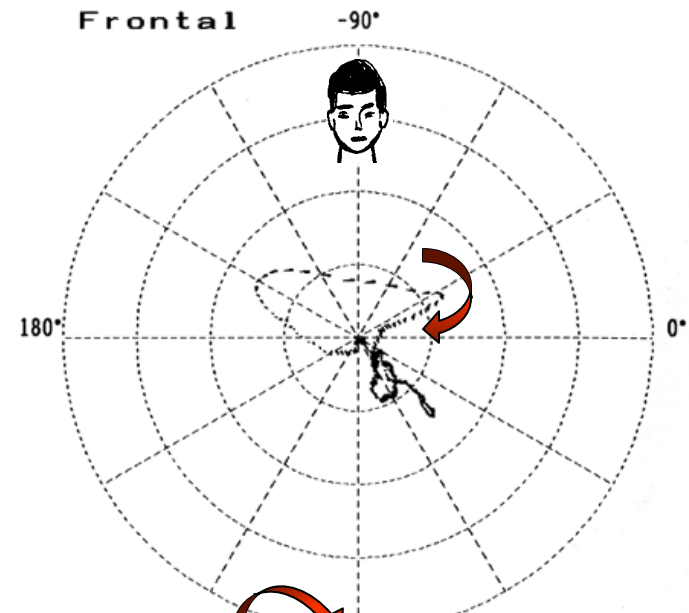

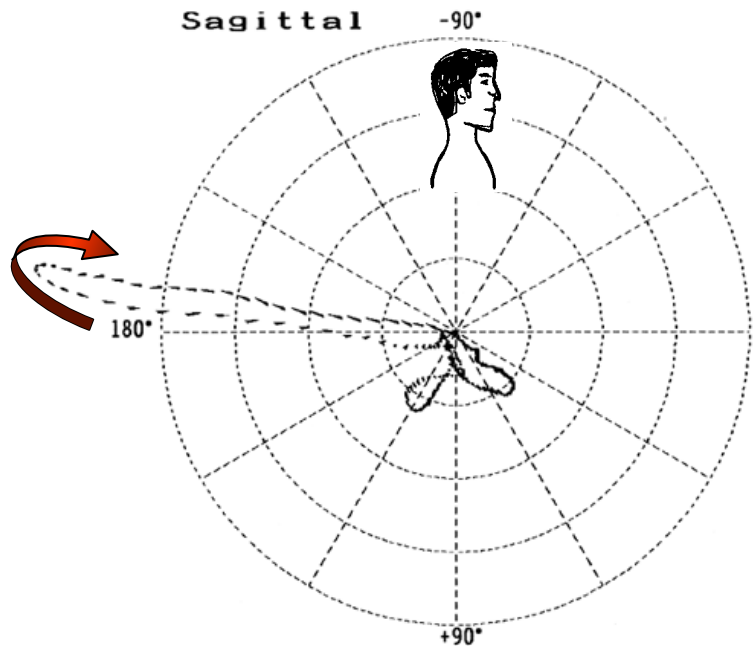

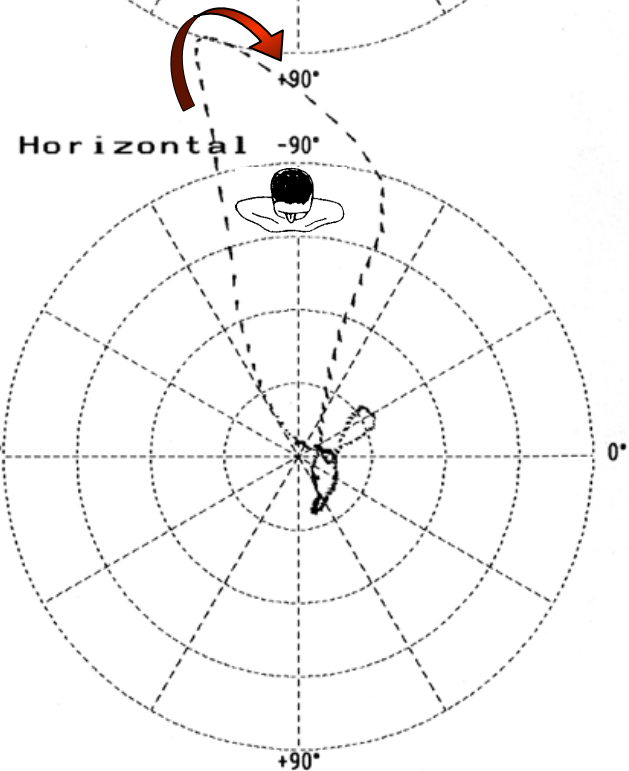

ECG/VCG CORRELATION FRONTAL PLANE



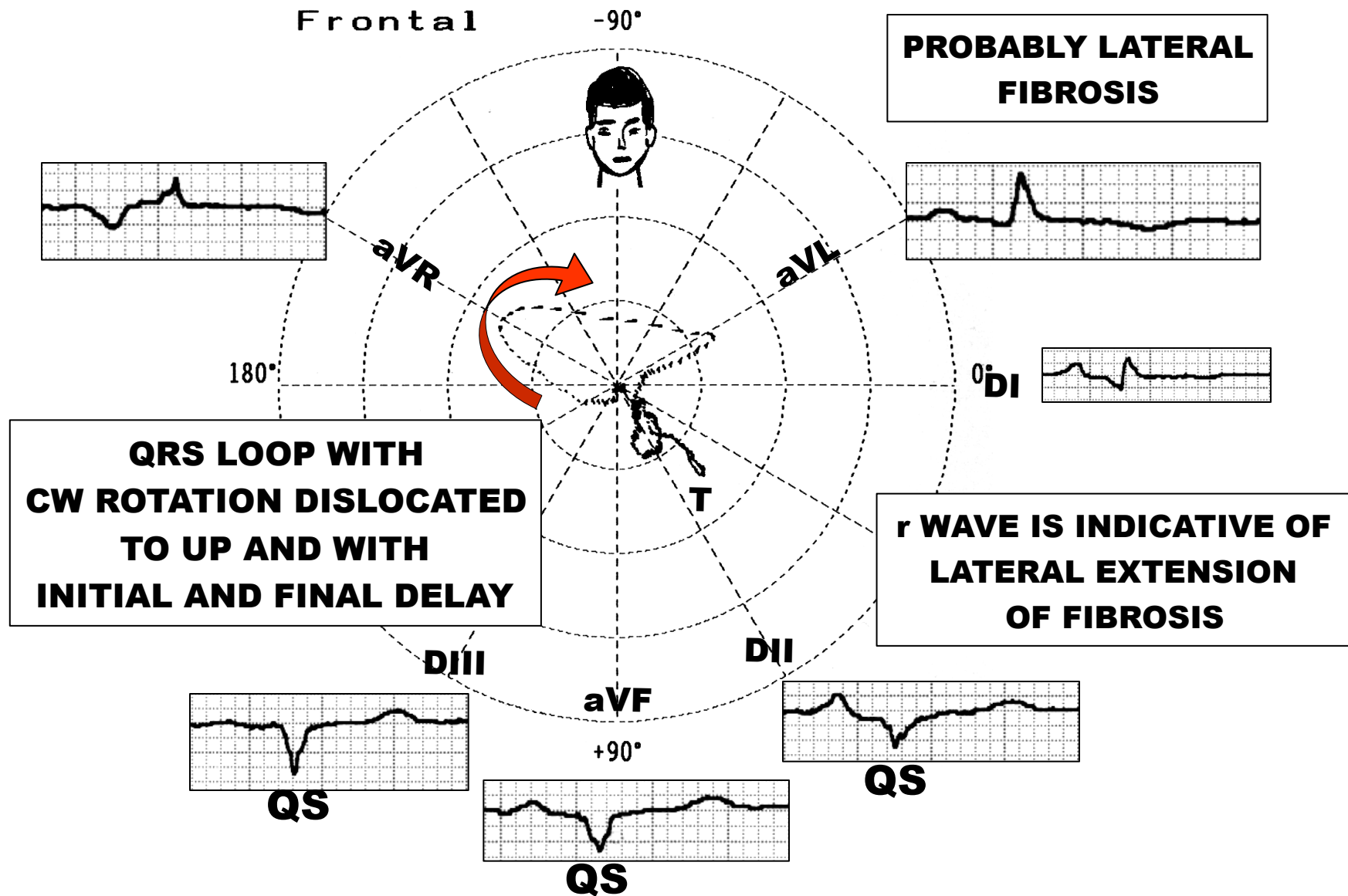

Horizontal -90°

